Do not assume content reflects current scientific knowledge, policies, or practices

Historic, archived document



1,8 892 E



BUILD EARLY FOR GOOD GROWTH-3

THE TEETH AND THEIR STRUCTURE

LIBRARY

★ NOV 2 6 1929 ★
U. S. Department of Agriculture

MOLAR TOOTH CUT LENGTHWISE



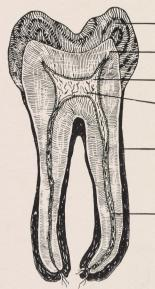

Pulp
Blood vessels and nerves
Cementum holding teeth in place in jaw bone
Root canal, with blood vessels and nerves

Enamel

Dentine

DIAGRAM OF THE IMPORTANT PARTS OF A TOOTH

28058-C





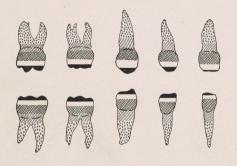

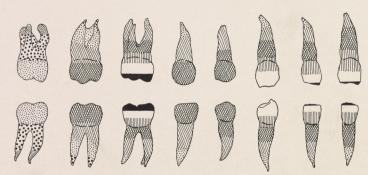

TEMPORARY TEETH

PERMANENT TEETH

FIFTH TO SEVENTH MONTH OF FOETAL LIFE

AT BIRTH

SIX TO NINE YEARS

LAST TWO MONTHS OF FOETAL LIFE

BIRTH TO ONE YEAR

NINE TO TWELVE YEARS

BIRTH TO ONE-HALF YEAR

ONE TO TWO YEARS

TWELVE TO FIFTEEN YEARS

SIX MONTHS TO ONE YEAR

TWO TO SIX YEARS

OVER FIFTEEN YEARS

ONE TO TWO YEARS

CALCIFICATION OF THE TEETH AT VARIOUS AGES

28057-C

BUILD EARLY FOR GOOD TEETH

Prepared by Office of Cooperative Extension Work, Extension Service, United States Department of Agriculture, Washington, D. C.